



CARDIORISK AAA SCREENING

Patient Name: SILVA, FRANCISCO Date: 12-08-2023

DOB: 03/28/1967 Sex: M

Referring Provider: SCOTT BELL

Vascular Technician: MICHELE WALTERS

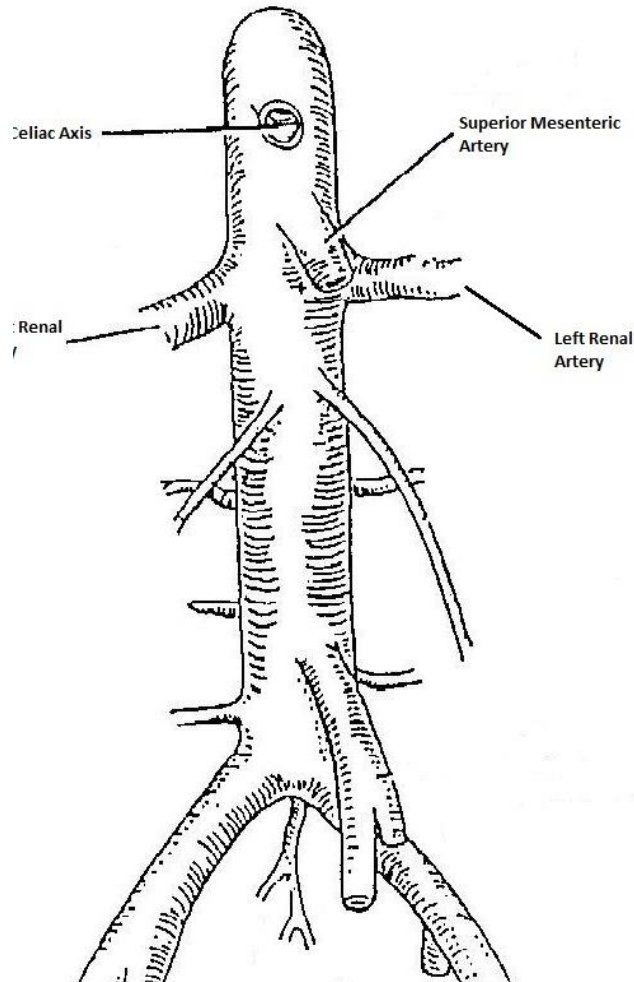

Aorta Prox

2.7 cm Trans X 2.8 cm AP

Aorta Mid

2.2 cm Trans X 2.1 cm AP

Aorta Distal

1.6 cm Trans X 1.8 cm AP

Comments: No Abdominal Aortic Dilatation / Aneurysm was identified in the submitted images. There was no plaque identified in the submitted images.



